

AD-753 375

GENETIC DISORDERS OF BILIRUBIN METABOLISM

Frank B. Johnson

Armed Forces Institute of Pathology  
Washington, D. C.

1972

DISTRIBUTED BY:

**NTIS**

National Technical Information Service  
U. S. DEPARTMENT OF COMMERCE  
5285 Port Royal Road, Springfield Va. 22151

AD-753375

Reprinted from THE LIVER:  
International Academy of Pathology Monograph No. 13 The Williams & Wilkins Co., Baltimore, Md  
Copyright © 1972 The International Academy of Pathology  
Printed in the United States of America

## Chapter 2

# Genetic Disorders of Bilirubin Metabolism\*

FRANK B. JOHNSON

Between 1900 and 1907 Gilbert and co-workers<sup>37,39</sup> reported on a mild jaundice they called simple familial cholemia or chronic simple icterus. Dameshek and Singer,<sup>24</sup> on the basis of careful perusal of these articles, stated that the familial cholemia of Gilbert *et al.* was in reality mild-hemolytic jaundice. In contrast, Dameshek and Singer presented two families with some members having chronic mild nonobstructive jaundice without hematologic or other laboratory evidence of hemolysis. Unfortunately, no histologic studies of the liver were included in their reports. Meulengracht<sup>37</sup> made a noteworthy review of a condition he called *ikterus intermittens juvenilis*. This entity was characterized by variable but slight jaundice along with lassitude when the jaundice was most evident. He stated that this was undoubtedly the same disease described by Gilbert *et al.* Meulengracht gave a concise summary of the observations of other workers who had made similar descriptions. He cited the histologic observations of Krarup and Roholm,<sup>33</sup> Welin,<sup>30</sup> and Alwall.<sup>2</sup> These authors found evidence of neither inflammatory disease nor cirrhosis. In some instances there was slight fatty infiltration of the liver.

It was Meulengracht's vivid description of the clinical features of his cases of mild fluctuating jaundice in young people (more jaundiced than sick) that came to mind while I was reviewing, with Dubin, a series of liver biopsy specimens showing unusual pigmentation. We had the opportunity of studying liver tissue and clinical records of 12 cases that formed a distinct clinicopathologic entity we called chronic idiopathic jaundice. The usual clinical features were chronic or intermittent jaundice, along with abdominal discomfort, fatigue, dark urine, and possible liver enlargement. The liver specimens all showed conspicuous dark granular pigment with centrilobular distribution. Our preliminary observations<sup>39, 30</sup> were reported as abstracts for oral presentation. Four of our 12 cases were those of Sprinz and Nelson. There was much friendly exchange of ideas and information between Dubin and Sprinz, so it was agreed that our definitive report<sup>32</sup> would be published simultaneously with that of Sprinz and Nelson.<sup>23</sup>

\* Armed Forces Institute of Pathology, Washington, D. C. The opinions or assertions contained herein are the private views of the author and are not to be construed as official or as reflecting the views of the Department of the Army or the Department of Defense.

Regrettably, many neglect the important contributions of these workers when eponymic designation of the clinicopathologic entity is made.

My task is not only to discuss chronic idiopathic jaundice but to deal with three other entities that share the features of familial disorders of bilirubin metabolism in the absence of hemolytic disease or obstruction of bile passage. The four conditions are fairly well defined, but there are nevertheless individual cases that defy attempts at precise assignment.

### GILBERT'S DISEASE

Mention has already been made of the reports of Gilbert *et al.*<sup>37-39</sup> early in the 20th century. I realize that these early papers may have included more than one entity. Modern technical procedures and increased knowledge of bilirubin metabolism enable us to separate a group of cases of what is commonly known as Gilbert's syndrome. The subject has been reviewed by Arias<sup>4</sup> and Billing, Williams, and Richards.<sup>13</sup> The patients suffer from mild jaundice and may have abdominal discomfort, malaise, and nausea. Studies of liver function generally yield normal results, and levels of glucuronyl transferase were originally regarded as normal. Most of the elevation of bilirubin in the serum is of the unconjugated variety. There is no bile in the urine. Light microscopy discloses no significant abnormality in liver structure. A report of Arias and London<sup>7</sup> indicated the possibility of a deficiency in glucuronyl transferase, a microsomal enzyme, in Gilbert's disease. This has been confirmed repeatedly.<sup>4, 14, 66</sup> Schaff, Lapis and Sáfrány<sup>70</sup> have shown interesting changes in mitochondria and a decrease in the rough endoplasmic reticulum, along with an increase in smooth endoplasmic reticulum. Conrad, Crosby, and Howie<sup>21</sup> reported a group of 20 patients with hereditary nonspherocytic hemolytic disease with shortened survival of red cells. The laboratory findings in the individuals were otherwise typical of those in Gilbert's disease. Survival of red cells has been investigated in too few cases.

### ROTOR'S DISEASE

In 1948 Rotor, Manahan, and Florentin<sup>64</sup> reported cases with the familial occurrence of mild fluctuating jaundice along with abdominal pain and elevated conjugated bilirubin. In only a single subject was a biopsy made. This was a 19-year-old girl whose liver appeared normal on histologic examination. Following this there were a few additional reports of similar cases. The first 9 of these were reviewed by Porush, Delman, and Feuer,<sup>65</sup> who added another case. The usual features of what has been called Rotor's syndrome are mild and occasionally fluctuating familial jaundice, beginning in childhood, sometimes with fatigability or epigastric pain and an elevation in serum bilirubin, principally of the conjugated variety. The general range of bilirubin is from 2 to 20 mg. per 100 ml. There may be prolonged retention of Bromsulphalein, but other liver function tests are often not noteworthy. There is generally roentgen visualization of the gallbladder by oral cholecystography. The liver characteristically shows no histologic abnormality.<sup>71</sup>

The underlying mechanism of this disease has been thought to be a deficiency

in the ability of the liver to excrete conjugated bilirubin. Dollinger, Brandborg, Sartor, and Bernstein<sup>29</sup> have called attention to the possibility that there might be an additional factor, a hemolytic disorder as manifested by shortened red cell survival in the absence of other laboratory findings of a hemolytic process.

### CHRONIC IDIOPATHIC JAUNDICE

In 1954 Dubin and I<sup>32</sup> and Sprinz and Nelson<sup>73</sup> called attention to the previously mentioned clinicopathologic entity that Dubin and I have called chronic idiopathic jaundice. A more comprehensive review was made by Dubin<sup>30</sup> in 1958. The clinical symptoms are similar to those of Gilbert's and Rotor's diseases. They include fluctuating jaundice, epigastric distress, and fatigability. The liver may be enlarged. The accompanying elevation of bilirubin in the range of 1.5 to 6 mg per 100 ml. is principally of the conjugated variety. Other outstanding features of chronic idiopathic jaundice that tend to distinguish it from the Gilbert and Rotor forms are dark urine, failure of gallbladder visualization on cholecystography, and conspicuous dark brown, iron-free pigment in centrilobular hepatic cells (Fig. 1). As in our original description, the pigment remains unidentified. Dubin stressed catabolic products of hemoglobin such as the mesobilifuscins as possible precursors. I favored the concept that the pigment was derived from oxidation and polymerization of unsaturated fatty acids and was thus related to the lipochromes (less ambiguously, the lipo-



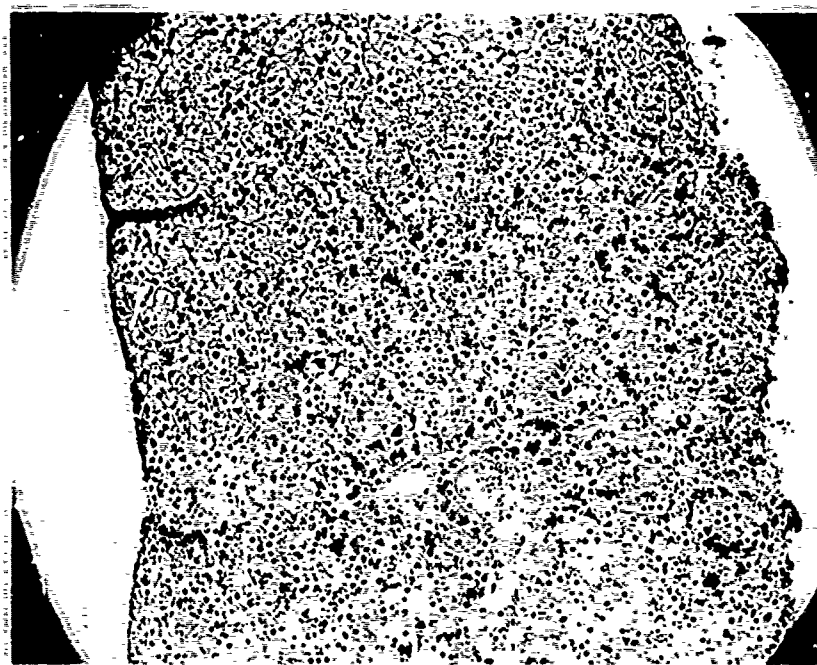

FIG. 1. Liver, chronic idiopathic jaundice. Ferric ferriyanide:  $\times 240$ . (AFIP Neg. 54-1167-3.)

fuscins). Bynum<sup>17</sup> reported a case of chronic idiopathic jaundice in 1957 with repeated melanuria. He stated that his pathologist interpreted the liver pigment to be melanin. In 1964 Bernhardt<sup>12</sup> and Levrat, Brette, and Tissot<sup>55</sup> again reported on chronic idiopathic jaundice with melanuria. Sonnet, Steichen-Defalque, and Brisbois<sup>72</sup> also reported such an entity in 1969. Wegmann *et al.*<sup>79</sup> have made careful histochemical studies, including spectrophotometry, and concluded that the pigment in chronic idiopathic jaundice is a melanin (adrenochrome) not derived from tyrosine. We have isolated the pigment from a typically affected liver, by differential centrifugation, and examined it by infrared spectrophotometry and x-ray diffraction after prolonged lipid extraction, trypsinization, and acid hydrolysis. The results<sup>46</sup> are in agreement with the observations of Bonner and Duncan<sup>15</sup> in respect to the infrared spectra of melanins and with those of Thathachari and Blois<sup>76</sup> on the structure of catechol melanins.

Electron microscopy<sup>79, 19, 34, 41, 45, 52, 60, 61, 63, 75, 77</sup> has failed to demonstrate consistent morphologic defects to account for the deficiency in hepatic excretion of conjugated bilirubin as well as other organic anions. The electron microscope also fails to reveal the fundamental nature of the pigment. It is obvious that the latter is different from the usual form of hepatic lipofuscin and that it also differs from melanin identified in other sites. It appears to be confined to lysosomes and may be composed of two or more constituents. In individual cases in which serial biopsy samples have been obtained, the quantity of pigment remains essentially constant. Hunter, Sparks, and Flinner<sup>44</sup> report a case of severe hepatitis in a patient with chronic idiopathic jaundice whose regenerated liver cells lacked the pigment, which later, however, reappeared.

The fundamental biochemical lesion in chronic idiopathic jaundice is not known. It has been thought that the liver is fully capable of conjugating bilirubin but that there is an impairment in its secretion by hepatic cells. Billing, Williams, and Richards,<sup>13</sup> however, found a deficiency in hepatic uptake and conjugation in 2 of 5 cases designated as instances of Dubin-Johnson and Rotor syndromes. There is delay in excretion and regurgitation of Bromsulphalein.<sup>18, 56, 81</sup> Oral cholecystography results in no visualization or only faint visualization of the gallbladder.<sup>83</sup> Various anions exhibit diminished secretion.

Cornelius and associates have reported a useful animal model for the study of the disease in the form of a herd of mutant sheep.<sup>1, 5, 22-26, 58, 59, 78</sup> The histologic (Fig. 2) and chemical findings in these are almost identical with those in human patients except for the existence of photosensitivity in the former.

#### CRIGLER-NAJJAR DISEASE

In 1952 Crigler and Najjar<sup>27</sup> reported on a condition that they called "congenital familial nonhemolytic jaundice with kernicterus." The 7 patients were all infants from three consanguineous marriages. They had marked elevation of unconjugated bilirubin but showed no other evidence of altered liver function and no significant histologic changes except for intracanalicular bile thrombi. All also suffered from kernicterus. Childs and Najjar<sup>19</sup> reported 2 additional members of the kindred with elevated unconjugated bilirubin but no kernic-

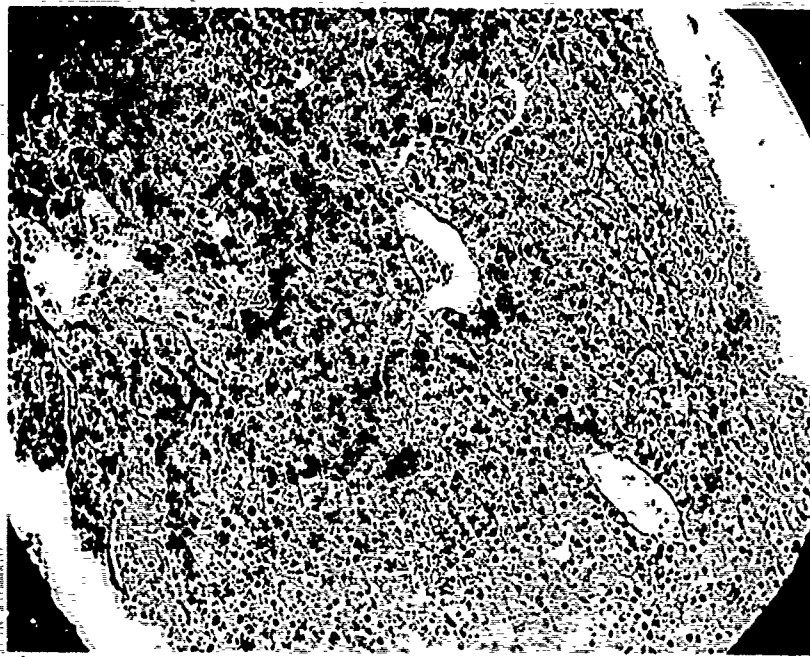

FIG. 2. Liver, mutant Corriedale sheep. Ferric ferricyanide;  $\times 240$ . (AFIP Neg. 54-1167-4.)

terus. A few other cases have also been reported.<sup>9, 36, 42, 43, 47, 74, 82</sup> Hematologic studies have shown no abnormalities related to the jaundice, and significant structural abnormalities have not been demonstrated. Minio-Paluello, Gautier, and Magnenat<sup>82</sup> regarded the enlarged intercellular spaces they observed by electron microscopy in their case as evidence of hepatic immaturity. The significant abnormality in the disease is a deficiency in glucuronyl transferase activity.<sup>20</sup> There are, in fact, two forms of the disease: one in which there is severe jaundice and that fails to respond to phenobarbital stimulation; the other is mild with some glucuronyl transferase activity and a reduction in levels of circulating unconjugated bilirubin on treatment with phenobarbital.<sup>84</sup> In the first form, death in infancy is likely. In the latter, survival to adult years is possible.

A promising form of therapy is exposure to a bluish white fluorescent bulb to provide photochemical destruction of bilirubin.<sup>51, 54</sup> A mutant Wistar rat (Gunn) strain has proved to be a convenient animal counterpart<sup>3, 6, 35, 40, 46</sup> serving as a model for studies of hyperbilirubinemia caused by deficiency in glucuronyl transferase in the first form of the disease.

### EPILOG

The hereditary characteristics of the familial diseases of bilirubin metabolism have not been discussed in this paper, though many of the references cited give some of the details, and some include pedigrees. Definitive studies have not yet been made. Some reports<sup>11, 16, 61, 69, 83</sup> cite examples of what

appear to be different disorders in the same family or of persons having features of more than one disease. Edwards<sup>33</sup> reported the possibility of more than one form of chronic idiopathic jaundice. It is hoped that the situation will be clarified in the future, with full investigation of families, including liver biopsy, bilirubin fractionation, studies of red cell survival, assessment of glucuronyl transferase activity, studies of Bromsulphalein excretion, and cholecystography.

I subscribe to the views of Price<sup>37</sup> opposing eponymic nomenclature. I also agree with Dubin,<sup>31</sup> however, who made the following statement: "I know that hybrids exist, but until I know the exact parentage of our strange hepatic animals I prefer to be mulish enough to suspend judgment about their ancestry and to call them by their original names."

## REFERENCES

1. Alper, S., Mosher, M., Shanske, A., and Arias, I. M. Multiplicity of hepatic excretory mechanisms for organic anions. *J. Gen. Physiol.* 53: 238-247, 1969.
2. Alwall, N. On hereditary, nonhemolytic bilirubinemia. *Acta Med. Scand.* 123: 560-595, 1946.
3. Arias, I. M. A defect in microsomal function in nonhemolytic acholuric jaundice. *J. Histochem. Cytochem.* 7: 250-252, 1959.
4. Arias, I. M. Chronic unconjugated hyperbilirubinemia without overt signs of hemolysis in adolescents and adults. *J. Clin. Invest.* 41: 2233-2245, 1962.
5. Arias, I. M., Bernstein, L., Toffler, C. C., Novikoff, A. B., and Essner, E. Black liver disease in Corriedale sheep; a new mutation affecting hepatic excretory function. *J. Clin. Invest.* 43: 1249-1250, 1964.
6. Arias, I. M., Johnson, L., and Wolfson, S. Biliary excretion of injected conjugated and unconjugated bilirubin by normal and Gunn rats. *Am. J. Physiol.* 200: 1091-1094, 1961.
7. Arias, I. M., and London, I. M. Bilirubin glucuronide formation in vitro: demonstration of a defect in Gilbert's disease. *Science* 126: 565-564, 1957.
8. Aziz, M. A., and Siddiqui, A. R. Congenital familial nonhemolytic hyperbilirubinemia in an adult with central nervous system derangement. *Gastroenterology* 52: 254-258, 1967.
9. Barone, P. Pure intracellular cholestasis. Ultrastructural studies of two cases of Dubin-Johnson syndrome and non-icteric patients treated with chlorpromazine. *Virchows Arch. [Pathol. Anat.]* 341: 43-55, 1966.
10. Barone, P., Infrerera, C., and Tigano, F. Clinical histochemical and ultrastructural study of two cases of the Dubin-Johnson-Rotor syndrome. *Arch. Ital. Ass. Ital. Pathol.* 39: 431-478, 1965.
11. Barth, R. F., Grimley, P. M., Berk, P. D., Bloomer, J. R., and Howe, R. B. Excess lipofuscin accumulation in constitutional hepatic dysfunction (Gilbert's syndrome). *Arch. Pathol.* 91: 41-47, 1971.
12. Bernhardt, F. Dubin-Johnson chronic idiopathic icterus with melanuria. *Z. Gesamte Inn. Med.* 19: 824-826, 1964.
13. Billing, B. H., Williams, R., and Richards, T. G. Defects in hepatic transport of bilirubin in congenital hyperbilirubinaemia: an analysis of plasma bilirubin disappearance curves. *Clin. Sci.* 27: 245-257, 1964.
14. Black, M., and Billing, B. H. Hepatic bilirubin UDP-glucuronyl transferase activity in liver disease and Gilbert's syndrome. *N. Engl. J. Med.* 280: 1266-1271, 1969.
15. Bonne, T. G., and Duncan, A. Infrared spectra of some melanins. *Nature (Lond.)* 194: 1078-1079, 1962.
16. Burt, H. R., Anderson, V. E., Foulk, W. T., Raggenstoss, A. H., Scheenfield, L. G., and Dickson, E. R. Studies of chronic idiopathic jaundice (Dubin-Johnson syndrome). *Gastroenterology* 51: 619-630, 1966.
17. Bynum, W. T. Mayo-hepatic icterus. *Gastroenterology* 33: 97-103, 1957.
18. Charbonnier, A., and Brishois, P. Note on bromsulphthalein clearance in Dubin-Johnson's jaundice. *Rev. Med. Chir. Mal. Foie* 35: 75-78, 1950.

19. Childs, B., and Najjar, V. A. Familial nonhemolytic jaundice with kernicterus. *Pediatrics* 18: 369-377, 1956.
20. Childs, B., Sidbury, I. B., and Migeon, C. J. Glucuronic acid conjugation by patients with familial nonhemolytic jaundice and their relatives. *Pediatrics* 23: 903-913, 1959.
21. Conrad, M. E., Crosby, W. H., and Howie, D. L. Hereditary non-spherocytic hemolytic disease. *Am. J. Med.* 29: 811-819, 1960.
22. Cornelius, C. E. Organic anion transport in mutant sheep with congenital hyperbilirubinemia. *Arch. Environ. Health* 19: 852-856, 1969.
23. Cornelius, C. E. Animal models for human disease; Dubin-Johnson syndrome. *Comp. Path. Bull.* 2: 2, 1970.
24. Cornelius, C. E. Hepatic diseases in animals. In *Progress in Liver Diseases*—ed. by Popper, H., and Shaffer, F., p. 419. New York, Grune & Stratton, Inc., 1970.
25. Cornelius, C. E., Arias, I. M., and Osburn, B. I. Hepatic pigmentation with photosensitivity; a syndrome in Corriedale sheep resembling Dubin-Johnson syndrome in man. *J. Am. Vet. Med. Assoc.* 146: 709-713, 1965.
26. Cornelius, C. E., Osburn, B. I., Gronwell, R. R., and Cardinet, G. H., III. Dubin-Johnson syndrome in immature sheep. *Am. J. Dig. Dis.* 13: 1072-1076, 1968.
27. Crigler, J. F., Jr., and Najjar, V. A. Congenital familial nonhemolytic jaundice with kernicterus. *Pediatrics* 10: 169-170, 1952.
28. Dameshek, W., and Singer, K. Familial nonhemolytic jaundice: constitutional hepatic dysfunction with indirect van den Bergh reaction. *Arch. Intern. Med.* 67: 259-285, 1941.
29. Dollinger, M. R., Brandborg, L. L., Sartor, V. E., and Bernstein, J. M. Chronic familial hyperbilirubinemia; hepatic defect(s) associated with occult hemolysis. *Gastroenterology* 52: 875-881, 1967.
30. Dubin, I. N. Chronic idiopathic jaundice; a review of fifty cases. *Am. J. Med.* 24: 268-292, 1958.
31. Dubin, I. N. Rotor's syndrome and chronic idiopathic jaundice. *Arch. Intern. Med.* 110: 823-824, 1962.
32. Dubin, I. N., and Johnson, F. B. Chronic idiopathic jaundice with unidentified pigment in liver cells. *Medicine* 33: 155-197, 1954.
33. Edwards, R. H. The hereditary aspects of Dubin-Johnson-Sprinz syndrome. 8th Annual AFIP lecture, March 19, 1968, Washington, D. C.
34. Essner, E., and Navikoff, A. B. Human hepatocellular pigments and lysosomes. *J. Ultrastruct. Res.* 3: 374-391, 1960.
35. Flock, E. B., Bollman, J. L., and Owen, C. A., Jr. Conjugation of thyroid hormones and analogs by the Gunn rat. *Endocrinology* 77: 303-314, 1965.
36. Gardner, W. A., and Konigsmark, B. W. Familial nonhemolytic jaundice; bilirubiosis and encephalopathy. *Pediatrics* 43: 365-376, 1969.
37. Gilbert, A., Castaigne, J., and Lereboullet, P. Concerning familial icterus; contribution to the study of the biliary diathesis. *Bull. Soc. Med. Hop. Paris* 17: 948-959, 1900.
38. Gilbert, A., and Lereboullet, P. Simple familial cholemia. *Semaine Med.* 21: 241-243, 1901.
39. Gilbert, A., Lereboullet, P., and Herscher, M. The three congenital cholemiias. *Bull. Soc. Med. Hop. Paris* 24: 1203-1211, 1907.
40. Hamaker, L., and Schmid, R. Interference with bile pigment uptake in the liver by flavaspicic acid. *Gastroenterology* 53: 31-37, 1967.
41. Herman, J. D., Cooper, E. B., Takeuchi, A., and Sprinz, H. Constitutional hyperbilirubinemia with unconjugated bilirubin in the serum and pigment deposition in the liver; report of a case. *Am. J. Dig. Dis.* 9: 160-169, 1964.
42. Holman, G. H., and Goluboff, N. Studies of glucuronidation in three infants with familial congenital nonhemolytic jaundice. *J. Pediatr.* 61: 303-304, 1962.
43. Huang, P. W. H., Rozdilsky, B., Gerrard, J. W., Goluboff, N., and Holman, G. H. Crigler-Najjar syndrome in four of five siblings with postmortem findings in one. *Arch. Pathol.* 90: 536-542, 1976.
44. Hunter, F. M., Sparks, R. D., and Flinner, R. L. Hepatitis with resulting mobilization of hepatic pigment in a patient with Dubin-Johnson syndrome. *Gastroenterology* 47: 631-635, 1964.



45. Inferrera, C., and Motta, P. On the presence of centrioles, frequently multiple, in human liver cells associated with chronic idiopathic jaundice. *Virchows Arch. [Pathol Anat.]* 339: 327-330, 1965.
46. Javitt, N. B. Etheral and acyl glucuronide formation in the homozygous Gunn rat. *Am. J. Physiol.* 211: 424-428, 1966.
47. Jervis, G. A. Constitutional nonhemolytic hyperbilirubinemia with findings resembling kernicterus. *Arch. Neurol.* 81: 55-64, 1959.
48. Johnson, F. B. The pigment of chronic idiopathic jaundice. *J. Histochem. Cytochem.* 18: 674, 1970.
49. Johnson, F. B., and Dubin, I. N. Excessive lipochrome pigment in liver cells in constitutional hyperbilirubinemia. *Am. J. Pathol.* 29: 585, 1953.
50. Johnson, F. B., Dubin, I. N., and Botts, M. E. Observations on lipochrome pigment. *J. Histochem. Cytochem.* 1: 395, 1953.
51. Karon, M., Imach, D., and Schwartz, A. Effective phototherapy in congenital nonobstructive, nonhemolytic jaundice. *N. Engl. J. Med.* 292: 377-380, 1970.
52. Kobayashi, T., and Danjo, H. Electron microscopic findings in liver tissue in the Dubin-Johnson syndrome. *Jap. J. Clin. Med.* 25: 2137-2138, 1967.
53. Krarup, N. B., and Roholm, K. Liver biopsy in icterus intermittens juvenilis: histologic investigations. *Klin. Wochenschr.* 20: 193-196, 1941.
54. Land, V. J., Zarkowsky, H. S., and Vietti, T. J. Phototherapy for jaundice. *N. Engl. J. Med.* 282: 397, 1970.
55. Lévrat, M., Bratte, R., and Tissot, A. Chronic jaundice of the Dubin-Johnson type with melanuria. *Lyon Med.* 212: 1127-1142, 1964.
56. Marjema, E., de Fraiture, W. H., Niewig, H. O., and Arends, A. Familial chronic idiopathic jaundice (Dubin-Spitz disease) with a note on Bromsulphalein metabolism in this disease. *Am. J. Med.* 28: 42-50, 1960.
57. Meulengracht, E. A review of chronic intermittent juvenile jaundice. *N. J. Med.* 16: 83-98, 1947.
58. Mia, A. S., Gronwall, R. R., and Cornelius, C. E. Bilirubin-<sup>14</sup>C turnover studies in normal and mutant southdown sheep with congenital hyperbilirubinemia. *Proc. Soc. Exp. Biol. Med.* 133: 955-959, 1970.
59. Mia, A. S., Gronwall, R. R., and Cornelius, C. E. Unconjugated and conjugated bilirubin transport in normal and mutant Corriedale sheep with Dubin-Johnson syndrome. *Proc. Soc. Exp. Biol. Med.* 135: 33-37, 1970.
60. Minio, F., Gautier, A., and Maguenat, P. The ultrastructure of human liver in chronic idiopathic jaundice. III. Pigmentary inclusions in Gilbert's, Rotor's Dubin-Johnson syndrome. *Z. Zellforsch. Mikrosk. Anat.* 72: 168-183, 1966.
61. Minio, F., and Gautier, A. Ultrastructure of the human liver in chronic idiopathic jaundice. IV. Mitochondria of unusual morphology and hepatocytic paracrystalline cytoplasmic inclusions. *Z. Zellforsch. Mikrosk. Anat.* 78: 267-279, 1967.
62. Minio-Paluello, F., Gautier, A., and Maguenat, P. Ultrastructure of the human liver in a case of Crigler-Najjar disease. *Acta Hepatosplenol. (Stuttg.)* 15: 65-71, 1968.
63. Muscatello, U., Mussini, I., and Agnolucci, M. T. The Dubin-Johnson syndrome—an electron microscopic study of the liver cell. *Acta Hepatosplenol. (Stuttg.)* 14: 162-170, 1967.
64. Pereira Lima, J. E., Litz, E., and Roisenberg, I. Hereditary nonhemolytic conjugated hyperbilirubinemia without abnormal liver cell pigmentation. *Am. J. Med.* 40: 628-633, 1966.
65. Porush, J. B., Delman, A. J., and Fessler, M. M. Chronic idiopathic jaundice with normal liver histology. *Arch. Intern. Med.* 109: 302-309, 1962.
66. Powell, L. W., Hemingway, E., Billing, B. H., and Sherlock, S. Idiopathic unconjugated hyperbilirubinemia-Gilbert's syndrome; a study of 42 families. *N. Engl. J. Med.* 277: 1108-1112, 1967.
67. Price, D. A. The case against eponymic nomenclature. *J. Am. Vet. Med. Assoc.* 158: 418-419, 1971.
68. Rotor, A. B., Manahan, L., and Florentin, A. Familial nonhemolytic jaundice with direct van den Bergh reaction. *Acta Med. Philipp.* 5: 37-49, 1948.

69. Samios, B., Pougouras, P., and Theodosiou, A. Lipochrome hepatosis without jaundice. *Acta Hepatosplenol. (Stuttg.)* 12: 93-98, 1965.
70. Schaff, Z., Lapis, K., and Sáfrány, L. Ultrastructural changes of the liver in patients with Gilbert's disease. *Beitr. Pathol. Anat.* 140: 54-70, 1969.
71. Schiff, L., Billing, B. H., and Oikawa, Y. Familial nonhemolytic jaundice with conjugated bilirubin in the serum. *N. Engl. J. Med.* 260: 1315-1318, 1959.
72. Sonnet, J., Steichen-Defalque, M., and Brisbois, P. Isolation and properties of a melanin obtained from urinary melanogens in a case of Dubin-Johnson disease. *Clin. Chim. Acta* 24: 325-333, 1969.
73. Sprinz, H., and Nelson, R. S. Persistent nonhemolytic hyperbilirubinemia associated with lipochrome-like pigment in liver cells: report of four cases. *Ann. Intern. Med.* 41: 952-962, 1954.
74. Sagar, P. Familial nonhemolytic jaundice. *Arch. Intern. Med.* 108: 189-195, 1961.
75. Tanikawa, K. Fine structure of the liver in Dubin-Johnson syndrome. *Kurume Med. J.* 12: 86-91, 1965.
76. Thathachari, Y. T., and Blois, M. S. Physical studies on melanins. *Biophys. J.* 9: 77-79, 1968.
77. Toker, C., and Trevino, N. Hepatic ultrastructure in chronic idiopathic jaundice. *Arch. Pathol.* 80: 453-460, 1965.
78. Upson, D. W., Gronwall, R. R., and Cornelius, C. E. Maximal hepatic excretion of bilirubin in sheep. *Proc. Soc. Exp. Biol. Med.* 134: 9-12, 1970.
79. Wegmann, R., Caroli, J., Eteve, J., Rangier, M., Charbonnier, A., and Brisbois, J. Histochemical, chemical and spectrographic study of the abnormal pigment of Dubin-Johnson disease. *Ann. Histochim.* 5: 71-99, 1960.
80. Welin, G. Concerning nonhemolytic jaundice with negative direct van den Bergh reaction. *Nord. Med.* 25: 575-581, 1945.
81. Wheeler, H. O., Meltzer, J. I., and Bradley, S. E. Biliary transport and hepatic storage of sulfobromophthalein sodium in the unanesthetized dog, in normal man, and in patients with hepatic disease. *J. Clin. Invest.* 39: 1131-1144, 1960.
82. Whittington, G. I. Congenital nonhemolytic icterus with damage to the central nervous system. *Pediatrics* 25: 437-441, 1960.
83. Welf, R. L., Pizette, M., Richman, A., Dreiling, D. A., Jacobs, W., Fernandez, O., and Popper, H. Chronic idiopathic jaundice; a study of two afflicted families. *Am. J. Med.* 28: 32-41, 1960.
84. Yaffe, S. J., Levy, G., Matsuzawa, T., and Balish, T. Enhancement of glucuronide conjugating capacity in a hyperbilirubinemic infant due to apparent enzyme induction by phenobarbital. *N. Engl. J. Med.* 275: 1461-1465, 1966.

|                                 |   |
|---------------------------------|---|
| ACCESSION for                   |   |
| NTIS                            | Write Section <input checked="" type="checkbox"/> |
| DDC                             | Ref. Section <input type="checkbox"/>             |
| UNANNOUNCED                     | <input type="checkbox"/>                          |
| JUSTIFICATION                   |   |
| BY                              |   |
| DISTRIBUTION/AVAILABILITY CODES |   |
| Dist.                           | AVAIL. and/or SPECIAL                             |
| A                               | 20  |